

# AB-Abdomen최신기출자료 & AB-Abdomen최신인증시험덤프데모



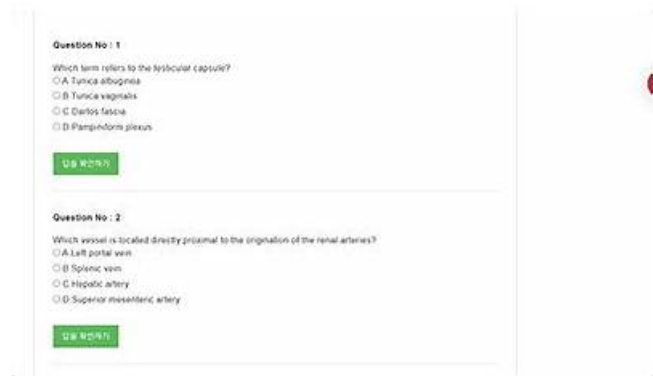

그 외, ITDumpsKR AB-Abdomen 시험 문제집 일부가 지금은 무료입니다: <https://drive.google.com/open?id=1qxy0WYW4Kiu7fQAZNJ69VQn-HhKKIEd>

ARDMS인증 AB-Abdomen시험에 도전하고 싶으시다면 최강 시험패스율로 유명한ITDumpsKR의 ARDMS인증 AB-Abdomen덤프로 시험공부를 해보세요. 시간절약은 물론이고 가격도 착해서 간단한 시험패스에 딱 좋은 선택입니다. ARDMS 인증AB-Abdomen시험출제경향을 완벽하게 연구하여ITDumpsKR에서는ARDMS 인증AB-Abdomen시험대비덤프를 출시하였습니다. ITDumpsKR제품은 고객님의 IT자격증 취득의 앞길을 힘히 비추어드립니다.

## ARDMS AB-Abdomen 시험요강:

주제	소개
주제 1	<ul style="list-style-type: none"> <li>• <b>Clinical Care, Practice, and Quality Assurance:</b> This section of the exam tests the competencies of clinical ultrasound specialists and focuses on integrating patient care standards, clinical data, and procedural accuracy in abdominal imaging. It assesses the candidate ability to follow established medical guidelines, ensure correct measurements, and provide assistance during interventional or diagnostic procedures. Additionally, this domain emphasizes maintaining high-quality imaging practices and ensuring patient safety. Effective communication, adherence to protocols, and continuous quality improvement are key aspects of this section.</li> </ul>
주제 2	<ul style="list-style-type: none"> <li>• <b>Abdominal Physics:</b> This section of the exam measures the knowledge of ultrasound technicians in applying imaging physics principles to abdominal sonography. It includes understanding how to optimize ultrasound equipment settings for the best image quality and how to identify and correct imaging artifacts that can distort interpretation. Candidates should demonstrate technical proficiency in handling transducers, adjusting frequency, and managing depth and gain to obtain clear, diagnostic-quality images while minimizing errors caused by acoustic artifacts.</li> </ul>
주제 3	<ul style="list-style-type: none"> <li>• <b>Pathology, Vascular Abnormalities, Trauma, and Postoperative Anatomy:</b> This section of the exam evaluates the abilities of diagnostic medical sonographers and covers the detection and analysis of diseases, vascular issues, trauma-related damage, and surgical alterations in abdominal anatomy. Candidates are expected to identify abnormal growths, inflammations, obstructions, or vascular irregularities that may affect abdominal organs. They must also recognize post-surgical changes and assess healing or complications through imaging. The emphasis is on correlating pathological findings with clinical data to produce precise diagnostic reports that guide further medical management.</li> </ul>

주제 4	<ul style="list-style-type: none"> <li>• Anatomy, Perfusion, and Function: This section of the exam measures the skills of abdominal sonographers and focuses on evaluating the physical characteristics, blood flow, and overall function of abdominal structures. Candidates must understand how to assess organs such as the liver, kidneys, pancreas, and spleen for size, shape, and movement. It also involves analyzing perfusion to determine how effectively blood circulates through these organs. The goal is to ensure accurate interpretation of both normal and abnormal functions within the abdominal cavity using sonographic imaging.</li> </ul>
------	--

>> AB-Abdomen 최신 기출자료 <<

## AB-Abdomen 최신 인증시험 덤프 데모 & AB-Abdomen 시험문제 모음

ITDumpsKR는 여러분이 빠른 시일 내에 ARDMS AB-Abdomen 인증 시험을 효과적으로 터득할 수 있는 사이트입니다. ARDMS AB-Abdomen 덤프는 보장하는 덤프입니다. 만약 시험에서 떨어지셨다고 하면 우리는 무조건 덤프 전액 환불을 약속 드립니다. 우리 ITDumpsKR 사이트에서 ARDMS AB-Abdomen 관련 자료의 일부분 문제와 답 등 샘플을 제공함으로 여러분은 무료로 다운받아 체험해보실 수 있습니다. 체험 후 우리의 ITDumpsKR에 신뢰감을 느끼게 됩니다. ITDumpsKR의 ARDMS AB-Abdomen 덤프로 자신 있는 시험 준비를 하세요.

### 최신 ARDMS RDMS AB-Abdomen 무료 샘플 문제 (Q111-Q116):

#### 질문 # 111

In which segment is the solid mass located in this transverse image of the liver?

□

- A. Left medial
- B. Left lateral
- C. Right posterior
- D. Right anterior

**정답: C**

#### 설명:

The transverse ultrasound image of the liver shows a solid, hypoechoic mass located in the posterior aspect of the right lobe of the liver. In this view:

- \* The anterior aspect of the liver is at the top of the image (near the transducer).
- \* The posterior aspect is at the bottom (deeper).
- \* The right lobe occupies the majority of the screen on transverse imaging when the probe is placed in the epigastrium or right upper quadrant.

Anatomically, the right lobe of the liver is divided into anterior and posterior segments by the right hepatic vein in the coronal plane.

In transverse imaging:

- \* The right anterior segment lies closer to the anterior abdominal wall.
- \* The right posterior segment lies deeper (posteriorly).

Given that the mass is seen deep within the liver on the right side of the image, it is best localized to the right posterior segment (Segment VI or VII depending on the exact craniocaudal level).

Comparison of answer choices:

- \* A. Left lateral is located far to the left of the image and typically appears higher and more anterior on transverse scans.
- \* B. Left medial lies near the midline and would appear adjacent to the ligamentum teres or falciform ligament.
- \* C. Right anterior lies closer to the transducer (top of the image), not posteriorly.
- \* D. Right posterior - Correct. This is the segment shown deep in the right lobe of the liver.

References:

- Couinaud C. Liver anatomy: portal (and hepatic) segmentation. *Trans Assoc Am Physicians*. 1957.
- Rumack CM, Wilson SR, Charboneau JW, Levine D. *Diagnostic Ultrasound*, 5th ed. Elsevier; 2017.
- Hagen-Ansert SL. *Textbook of Diagnostic Sonography*, 8th ed. Elsevier; 2017.

#### 질문 # 112

Which renal condition is commonly associated with pyuria and leukocytosis?

- A. Nephrocalcinosis

- B. Acute pyelonephritis
- C. Staghorn calculus
- D. Renal cell carcinoma

**정답: B**

**설명:**

Acute pyelonephritis is a bacterial infection of the renal parenchyma and collecting system. Classic clinical findings include fever, flank pain, leukocytosis (elevated white blood cells), and pyuria (white blood cells in urine). Ultrasound may demonstrate renal enlargement, decreased echogenicity, and loss of corticomedullary differentiation.

\* Nephrocalcinosis (A) involves calcium deposition without infection.

\* Staghorn calculus (B) may lead to infection but is primarily characterized by obstructive uropathy.

\* Renal cell carcinoma (C) presents with hematuria and mass formation rather than infection symptoms.

Reference Extracts:

\* Rumack CM, Wilson SR, Charboneau JW, Levine D. Diagnostic Ultrasound. 5th ed. Elsevier, 2017.

Chapter: Kidneys.

\* Middleton WD, Kurtz AB, Hertzberg BS. Ultrasound: The Requisites. 3rd ed. Elsevier, 2015.

-

**질문 # 113**

What is the most common ultrasound appearance of the pancreas in mild acute pancreatitis?

- A. Heterogeneous
- B. Hypoechoic
- C. Normal
- D. Enlarged

**정답: D**

**설명:**

In mild acute pancreatitis, the pancreas often appears diffusely enlarged and slightly hypoechoic due to edema and inflammation. However, in very early or mild cases, the pancreas may still appear normal. Heterogeneous echotexture may develop in more severe or necrotizing pancreatitis.

According to Rumack's Diagnostic Ultrasound:

"In mild pancreatitis, the pancreas is commonly enlarged and hypoechoic due to inflammatory edema." Reference:

Rumack CM, Wilson SR, Charboneau JW, Levine D. Diagnostic Ultrasound. 5th ed. Elsevier, 2017.

AIUM Practice Parameter for the Performance of an Ultrasound Examination of the Abdomen, 2020.

-

**질문 # 114**

What is the adrenal disorder that produces excessive secretion of aldosterone?

- A. Conn syndrome
- B. Cushing disease
- C. Addison disease
- D. Waterhouse-Friderichsen syndrome

**정답: A**

**설명:**

Conn syndrome (primary hyperaldosteronism) results from excessive aldosterone secretion, often due to an adrenal adenoma, leading to hypertension, hypokalemia, and metabolic alkalosis. Cushing disease involves cortisol, Addison disease involves adrenal insufficiency, and Waterhouse-Friderichsen is associated with adrenal hemorrhage.

According to Rumack's Diagnostic Ultrasound:

"Conn syndrome is due to excessive secretion of aldosterone, often secondary to adrenal cortical adenoma." Reference:

Rumack CM, Wilson SR, Charboneau JW, Levine D. Diagnostic Ultrasound. 5th ed. Elsevier, 2017.

AIUM Practice Parameter for Adrenal Ultrasound, 2020.

-

**질문 # 115**

Which vascular condition is most consistent with patent cutaneous para-umbilical channels and portal hypertension?

- A. Caput medusae
- B. Esophageal varices
- C. Coronary vein varices
- D. Splenic vein varices

**정답: A**

**설명:**

Caput medusae refers to dilated paraumbilical veins due to portal hypertension. When portal venous pressure rises, collateral channels may open along the ligamentum teres and recanalized paraumbilical vein, resulting in visible dilated veins radiating from the umbilicus.

- \* Esophageal varices (B) are gastroesophageal collaterals.
- \* Coronary vein varices (C) involve gastric veins.
- \* Splenic vein varices (D) are typically localized to the splenic hilum.

Reference Extracts:

- \* Rumack CM, Wilson SR, Charboneau JW, Levine D. Diagnostic Ultrasound. 5th ed. Elsevier, 2017.
- \* Gore RM, Levine MS. Textbook of Gastrointestinal Radiology. 4th ed. Saunders, 2015.

**질문 # 116**

.....

ITDumpsKR는 응시자에게 있어서 시간이 정말 소중한다는 것을 잘 알고 있으므로 ARDMS AB-Abdomen덤프를 자주 업데이트 하고, 오래 되고 더 이상 사용 하지 않는 문제들은 바로 삭제해버리며 새로운 최신 문제들을 추가 합니다. 이는 응시자가 확실하고도 빠르게ARDMS AB-Abdomen덤프를 마스터하고ARDMS AB-Abdomen시험을 패스할 수 있도록 하는 또 하나의 보장입니다.

**AB-Abdomen최신 인증 시험 덤프데모 :** <https://www.itdumpskr.com/AB-Abdomen-exam.html>

- AB-Abdomen최신버전 인기 덤프문제 □ AB-Abdomen높은 통과율 인기 덤프문제 □ AB-Abdomen최신 시험 덤프자료 □ ✓ [www.koreadumps.com](http://www.koreadumps.com) □ ✓ □을(를) 열고⇒ AB-Abdomen ◀를 입력하고 무료 다운로드를 받으십시오AB-Abdomen시험덤프 샘플
- AB-Abdomen최신 기출자료 완벽한 시험덤프 샘플문제 다운 □ 《 [www.itdumpskr.com](http://www.itdumpskr.com) 》에서 검색만 하면[ AB-Abdomen ]를 무료로 다운로드할 수 있습니다AB-Abdomen높은 통과율 인기 덤프문제
- AB-Abdomen완벽한 덤프자료 □ AB-Abdomen퍼펙트 덤프 최신 데모문제 □ AB-Abdomen최신 업데이트 시험덤프문제 □ 【 [www.exampassdump.com](http://www.exampassdump.com) 】을 통해 쉽게 【 AB-Abdomen 】 무료 다운로드 받기AB-Abdomen높은 통과율 인기 덤프문제
- AB-Abdomen최신버전 시험덤프공부 □ AB-Abdomen최신 시험덤프자료 □ AB-Abdomen최신 인증시험 기출자료 □ ▷ AB-Abdomen ◀를 무료로 다운로드 하려면 { [www.itdumpskr.com](http://www.itdumpskr.com) } 웹사이트를 입력하세요AB-Abdomen최신 인증시험 기출자료
- 최신버전 AB-Abdomen최신 기출자료 덤프는 Abdomen Sonography Examination 시험패스의 유효 공부자료 □ 무료 다운로드를 위해 지금“ [www.koreadumps.com](http://www.koreadumps.com) ”에서 ( AB-Abdomen ) 검색AB-Abdomen높은 통과율 인기 덤프문제
- 최신버전 AB-Abdomen 실제 기출문제, ARDMS AB-Abdomen덤프자료문제, Abdomen Sonography Examination □ 【 [www.itdumpskr.com](http://www.itdumpskr.com) 】을 통해 쉽게▶ AB-Abdomen ◀무료 다운로드 받기AB-Abdomen높은 통과율 덤프공부 문제
- AB-Abdomen최신 기출자료 완벽한 시험덤프 샘플문제 다운 □ ✨ [www.pastip.net](http://www.pastip.net) □ ✨ □을(를) 열고 { AB-Abdomen }를 검색하여 시험 자료를 무료로 다운로드하십시오AB-Abdomen퍼펙트 덤프 최신 데모문제
- AB-Abdomen높은 통과율 덤프공부문제 □ AB-Abdomen완벽한 덤프자료 □ AB-Abdomen최신버전 시험덤프공부 □ ▶ [www.itdumpskr.com](http://www.itdumpskr.com) ◀은 ✨ AB-Abdomen □ ✨ □ 무료 다운로드를 받을 수 있는 최고의 사이트입니다AB-Abdomen최신 덤프문제모음집
- 최신버전 AB-Abdomen최신 기출자료 덤프는 Abdomen Sonography Examination 시험패스의 유효 공부자료 □ ▶ [kr.fast2test.com](http://kr.fast2test.com) ◀에서 □ AB-Abdomen □를 검색하고 무료로 다운로드하세요AB-Abdomen높은 통과율 시험덤프 공부
- AB-Abdomen최신 기출자료 덤프 업데이트 버전 □ ▶ [www.itdumpskr.com](http://www.itdumpskr.com) □ 웹사이트에서 □ AB-Abdomen □를 열고 검색하여 무료 다운로드AB-Abdomen시험대비 덤프 최신자료

- AB-Abdomen시험대비 덤프데모 □ AB-Abdomen최고품질 덤프문제보기 □ AB-Abdomen높은 통과율 덤프 공부문제 □ 무료 다운로드를 위해[ AB-Abdomen ]를 검색하려면 ➡ [www.koreadumps.com](http://www.koreadumps.com) □□□을(를) 입력하십시오 AB-Abdomen높은 통과율 덤프공부문제
- [www.stes.tyc.edu.tw](http://www.stes.tyc.edu.tw), [www.stes.tyc.edu.tw](http://www.stes.tyc.edu.tw), [writeablog.net](http://writeablog.net), [wibki.com](http://wibki.com), [disqus.com](http://disqus.com), [myportal.utt.edu.tt](http://myportal.utt.edu.tt), [myportal.utt.edu.tt](http://myportal.utt.edu.tt), [myportal.utt.edu.tt](http://myportal.utt.edu.tt), [myportal.utt.edu.tt](http://myportal.utt.edu.tt), [myportal.utt.edu.tt](http://myportal.utt.edu.tt), [myportal.utt.edu.tt](http://myportal.utt.edu.tt), [myportal.utt.edu.tt](http://myportal.utt.edu.tt), [myportal.utt.edu.tt](http://myportal.utt.edu.tt), [myportal.utt.edu.tt](http://myportal.utt.edu.tt), [myportal.utt.edu.tt](http://myportal.utt.edu.tt), [witpacourses.com](http://witpacourses.com), [ru.globalshamanic.com](http://ru.globalshamanic.com), [www.stes.tyc.edu.tw](http://www.stes.tyc.edu.tw), [academy.sarkarijournal.com](http://academy.sarkarijournal.com), Disposable vapes

2026 ITDumpsKR 최신 AB-Abdomen PDF 버전 시험 문제집과 AB-Abdomen 시험 문제 및 답변 무료 공유:  
<https://drive.google.com/open?id=1qxgy0WYW4Kiu7fQAZNJ69VQn-HhKKIEd>